Top of Big Chair
 Mt. Norquay
 AB
 Elevation: 2030 m
 Aspect: E
 Specifics:

James Klemmensen
 25/11/2023 - 15:35
 Co-ord:
 Slope Angle: 30°
 Wind Loading:

Stability:
 Air Temperature:
 Sky Cover: CLR
 Precipitation: NO
 Wind: N Light Breeze

HS:41
 PF:41
 Layer Notes:



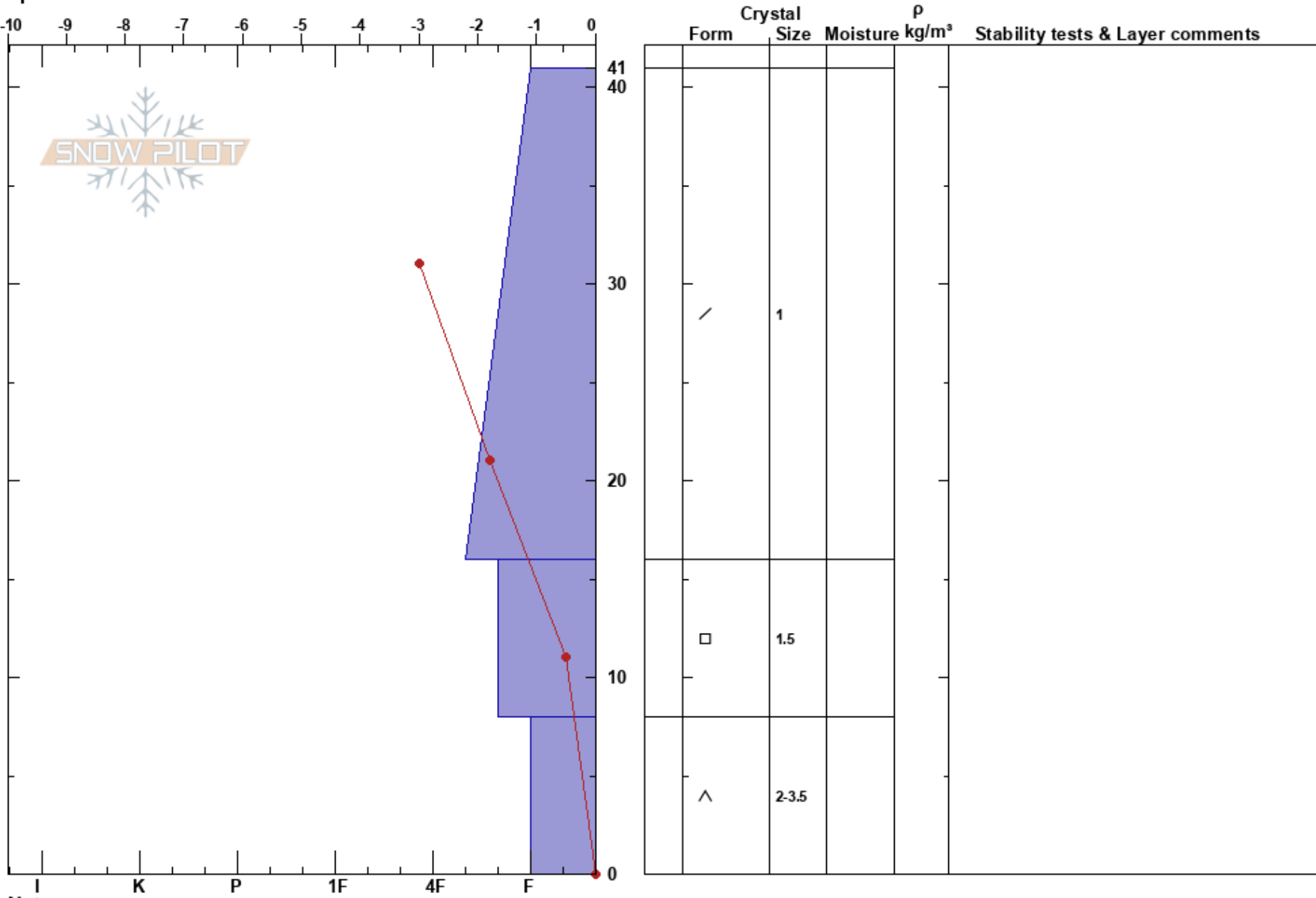

Notes: In study plot.

Basal MFcr not noted in plot - noticed pockets of it occasionally while setting up big chair, but very spotty / seems mostly to have faceted away from what I've seen.

Unable to complete effective CT, did some quick hand shears with no planar breaks.